Home

Press Releases

Digital Health Science News

JMIR Formative Research | Demonstrating Fetal Head Moldability and Brain Compression

On February 17, 2023 Tagged cephalopelvic disproportion, fetus, magnetic resonance imaging, obstetrics, parturition Edit This

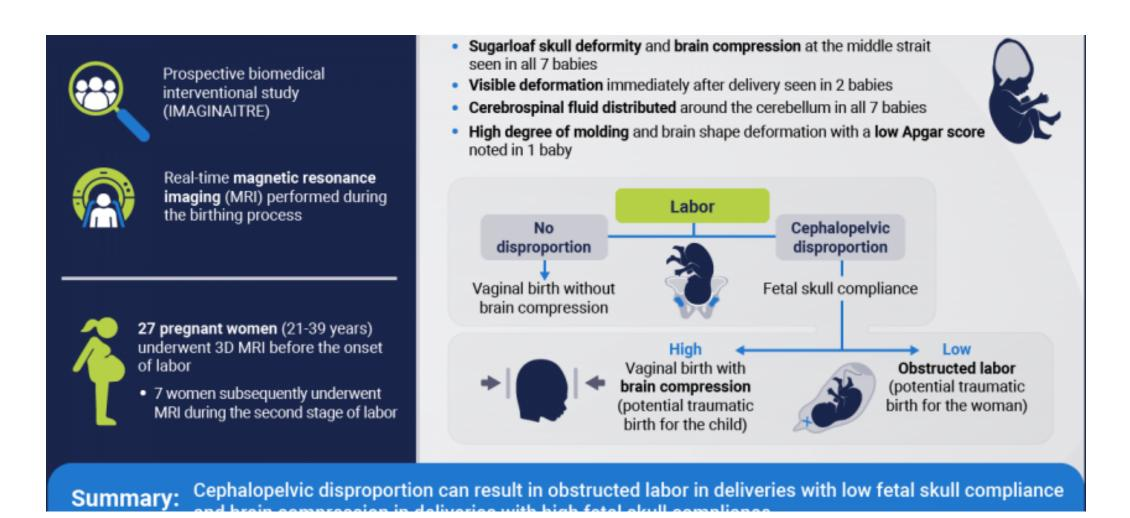

JMIR Publications published "Using Magnetic Resonance Imaging During Childbirth to Demonstrate Fetal Head Moldability and Brain Compression: Prospective Cohort Study" in their journal JMIR Formative Research, which mentions that improvements in risk assessment and anticipatory interventions are constantly needed. The birthing process is difficult to assess using simple imaging technology because the maternal bony pelvis and fetal skeleton interfere with visualizing the soft tissues.

Polygonal meshes for each part of the fetal body were used to study fetal head moldability and brain compression. In this case, observable brain shape deformation demonstrated that brain compression had occurred and was not necessarily well tolerated by the fetus.

Depending on fetal head moldability, these observations suggest that cephalopelvic disproportion can result in either obstructed labor or major fetal head molding with brain compression. MRI might be the best imaging technology to explore all combined aspects of cephalopelvic disproportion and achieve a better understanding of the underlying mechanisms of fetal head molding and moldability.

Dr Olivier Ami from the Clinique de la Muette – Ramsay Santé said, "Events occurring within the first few hours of birth can cause fetal cerebral palsy or maternal perineum trauma, determining a human's life trajectory."

Magnetic resonance imaging is a noninvasive and nonirradiating tool suitable for exploring the biomechanics of the birthing process and evaluating fetal well-being. A clinical protocol to achieve this goal requires numerous safeguards to ensure the same level of safety in the MRI suite as in the delivery room.

In 1948, Mengert described five components of cephalopelvic disproportion:

- 1. Size and shape of the bony pelvis,
- 2. Size of the fetal head,
- 3. Force exerted by the uterine contractions,
- 4. Moldability of the fetal head, and
- 5. Presentation and position of the fetal head.

Exploring these factors with imaging during birth is crucial to the prediction and prevention of cephalopelvic disproportion.

MRI is routinely used to explore fetal malformations antenatally and perform obstetric pelvimetry. However, despite the potential advantages of MRI when evaluating the birthing process in real time, these authors identified only a few sites worldwide with an open-field MRI near a maternity ward that would enable the exploration of childbirth in all positions.

The research team concluded in their JMIR Publications Research Output that their observations with MRI during childbirth suggest that, depending on fetal head moldability, cephalopelvic disproportion can result in either obstructed labor or apparent normal vaginal delivery with major fetal head molding and brain compression. The placental location could also be useful information for anticipating the presentation of the child at delivery.

###

DOI - https://doi.org/10.2196/27421

Full-text - https://formative.jmir.org/2022/11/e27421

Free Altmetric Report – https://jmir.altmetric.com/details/139497691

JMIR Publications is a leading, born-digital, open access publisher of 30+ academic journals and other innovative scientific communication products that focus on the intersection of health and technology. Its flagship journal, the

Keywords – parturition, magnetic resonance imaging, obstetrics, fetus, cephalopelvic disproportion

To learn more about JMIR Publications, please visit https://www.JMIRPublications.com or connect with us via:

Journal of Medical Internet Research, is the leading digital health journal globally in content breadth and visibility,

YouTube - https://www.youtube.com/c/JMIRPublications

and it is the largest journal in the medical informatics field.

Facebook - https://www.facebook.com/JMedInternetRes

Twitter - https://twitter.com/jmirpub

LinkedIn – https://www.linkedin.com/company/jmir-publications

Instagram - https://www.instagram.com/jmirpub/

Head Office – 130 Queens Quay East, Unit 1100 Toronto, ON, M5A 0P6 Canada

Media Contact - Communications@JMIR.org

The content of this communication is licensed under the terms of the Creative Commons Attribution License (https://creativecommons.org/licenses/by/4.0/), which permits unrestricted use, distribution, and reproduction in any medium, provided the original work, published by JMIR Publications, is properly cited.

Designed using Chromatic WordPress Theme. Powered by WordPress.

Type Search Term ...

Industry News

Job Postings

About

Recent Posts

- JMIR Formative Research | Demonstrating Fetal Head
 Moldability and Brain Compression
- JMIR Diabetes | Clinical Utility of Digital Therapeutic
 Intervention With Type 2 Diabetes
- JMIR Neurotechnology | A New Addition to the JMIR
 Publications Journal Portfolio
- Largest Decentralized Study of its Kind Shows High Levels of Engagement with Huma's Study App
- Findings Indicate That Digital Innovation in Oncology
 Lags Behind Other Therapeutic Areas

Archives

- February 2023
- January 2023
- December 2022
- November 2022October 2022
- September 2022
- August 2022
- July 2022
- June 2022May 2022
- April 2022
- March 2022
- February 2022January 2022
- December 2021
- November 2021
- October 2021September 2021
- August 2021
- July 2021June 2021
- May 2021
- April 2021March 2021
- December 2020October 2020
- September 2020
- June 2020May 2019
- April 2019
- January 2019December 2018
- November 2018
- October 2018July 2018
- May 2018
- March 2018

Categories

- Industry News
- Job Postings Press Releases
- Uncategorized

Previous Post: JMIR Diabetes | Clinical Utility of Digital Therapeutic Intervention With Type 2 Diabetes